

© 2006 Blackwell Publishing Ltd *Journal of Internal Medicine* 260: 395–403

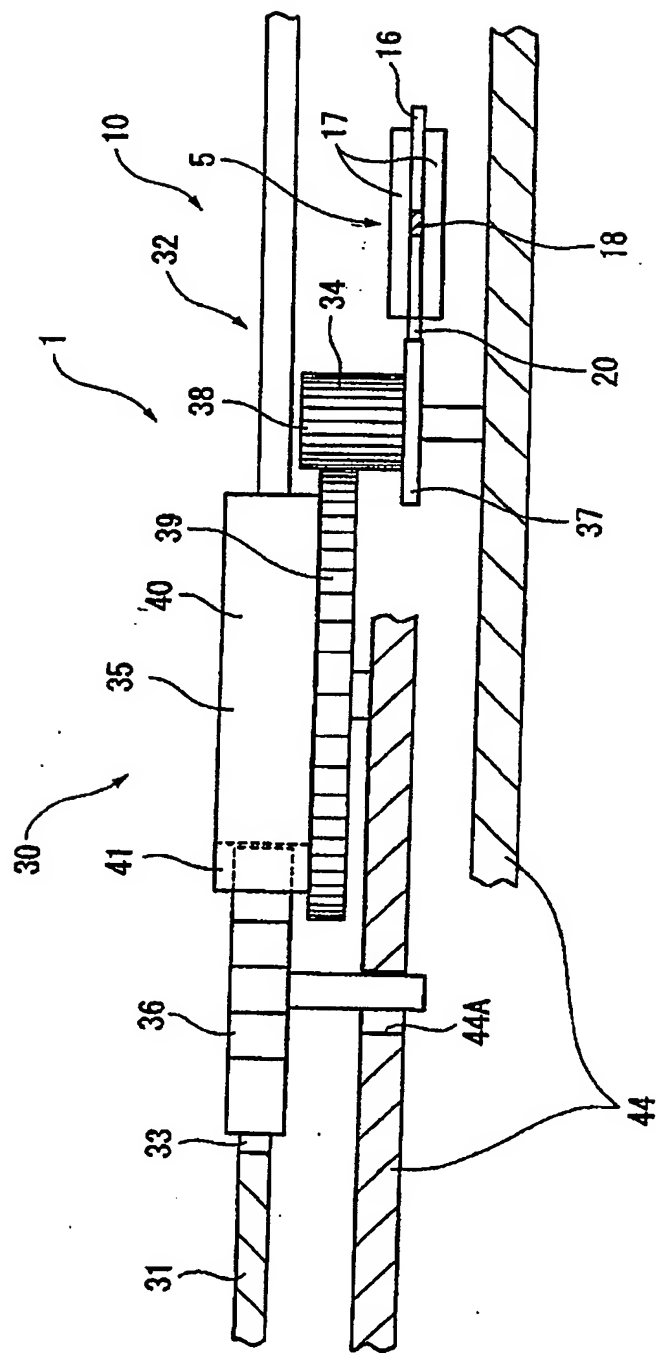

FIG.2

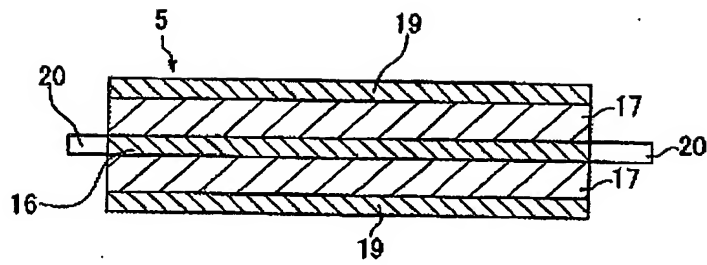

FIG. 3

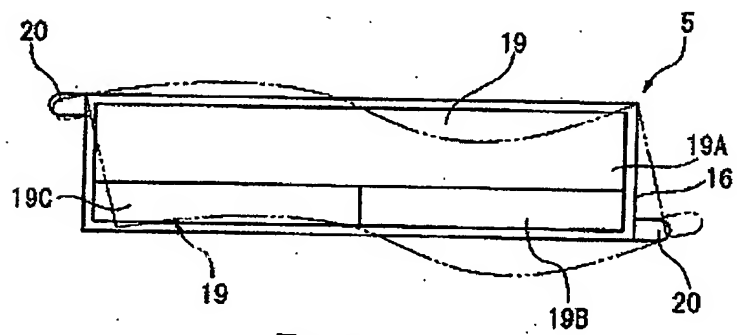

FIG. 4

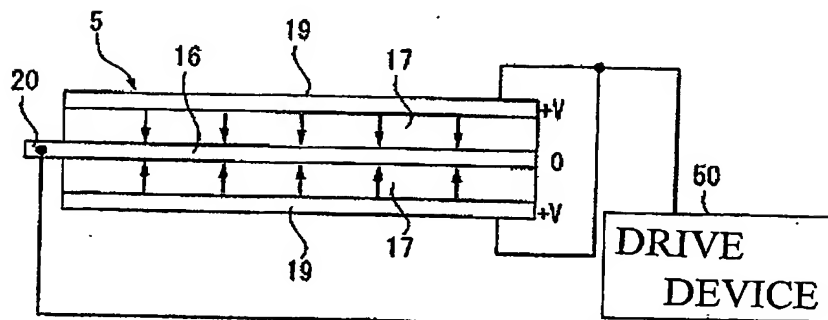

FIG. 5

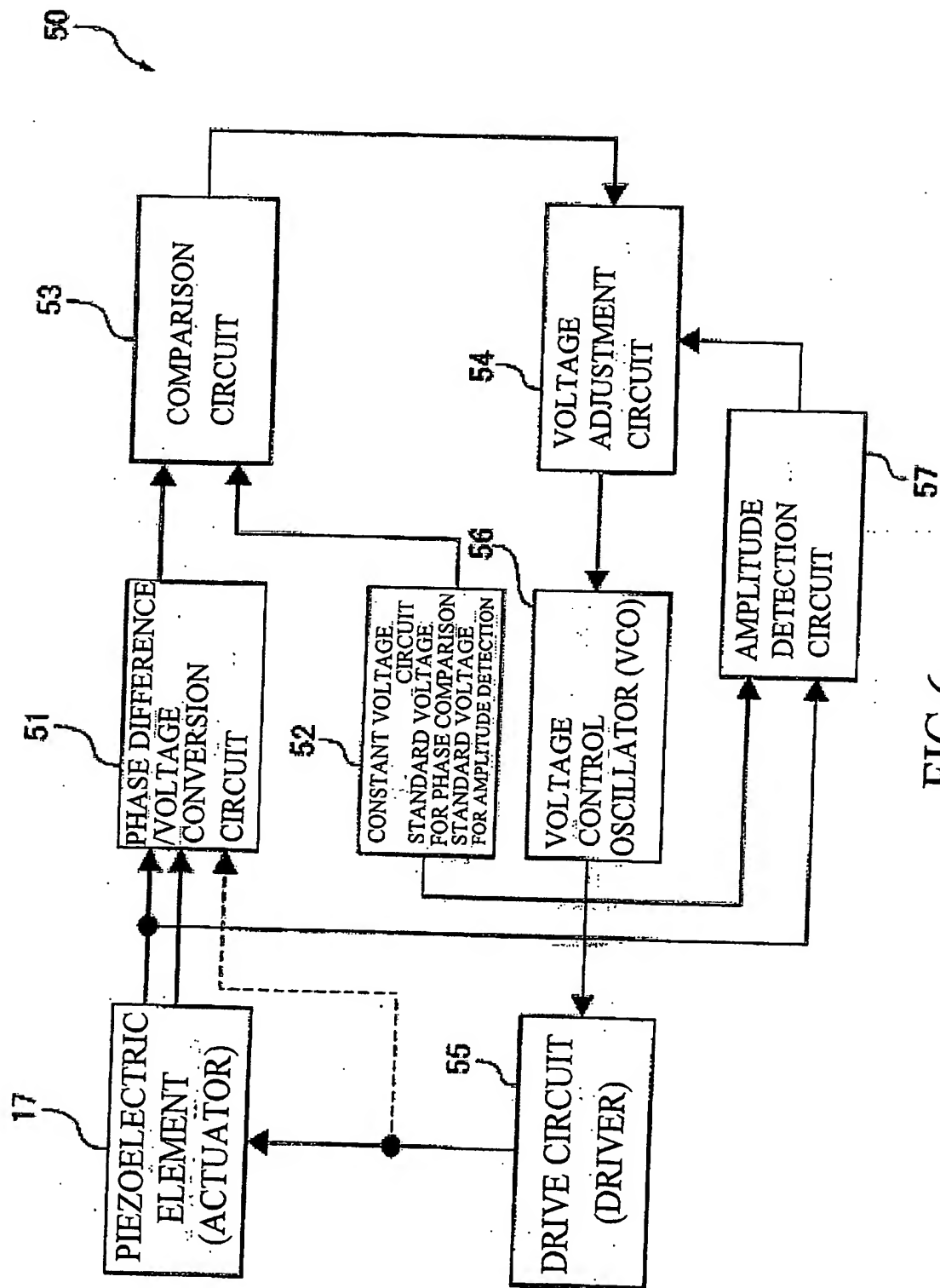

FIG.6



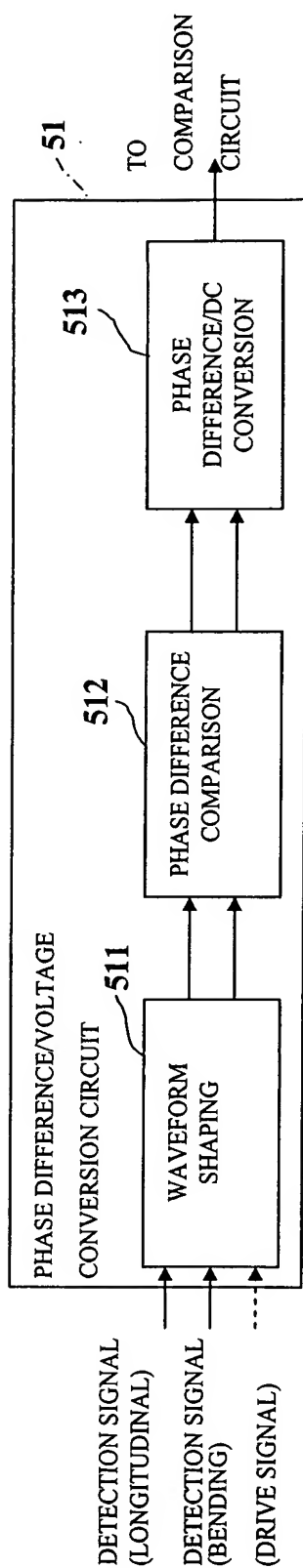

**FIG. 7A**



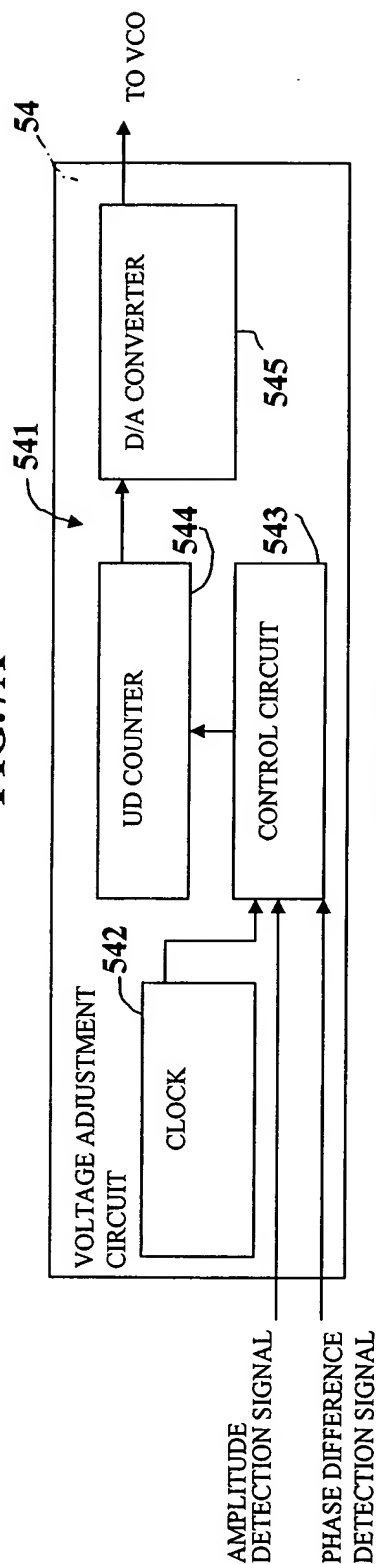

**FIG. 7B**



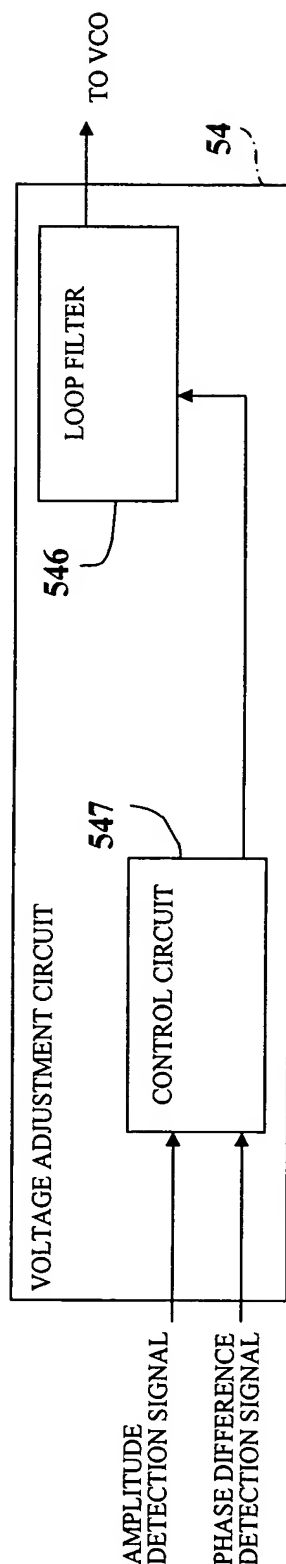

**FIG. 7C**

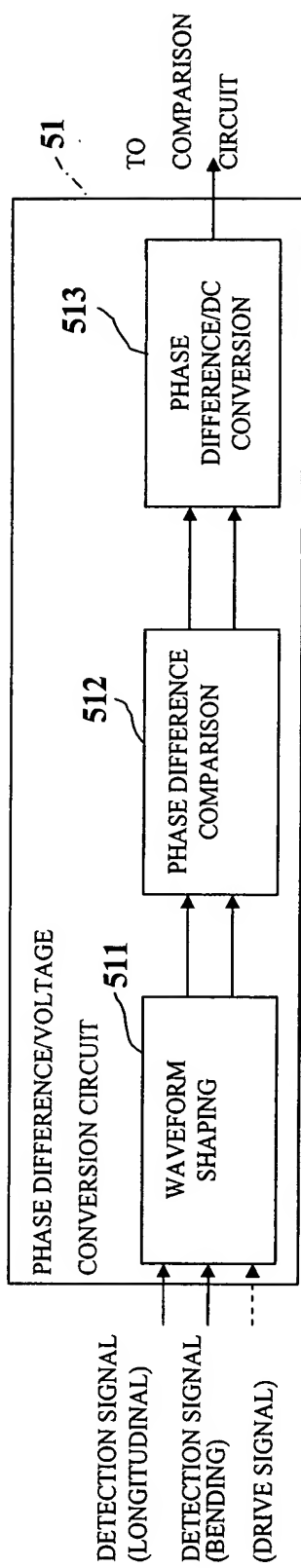

FIG. 7A

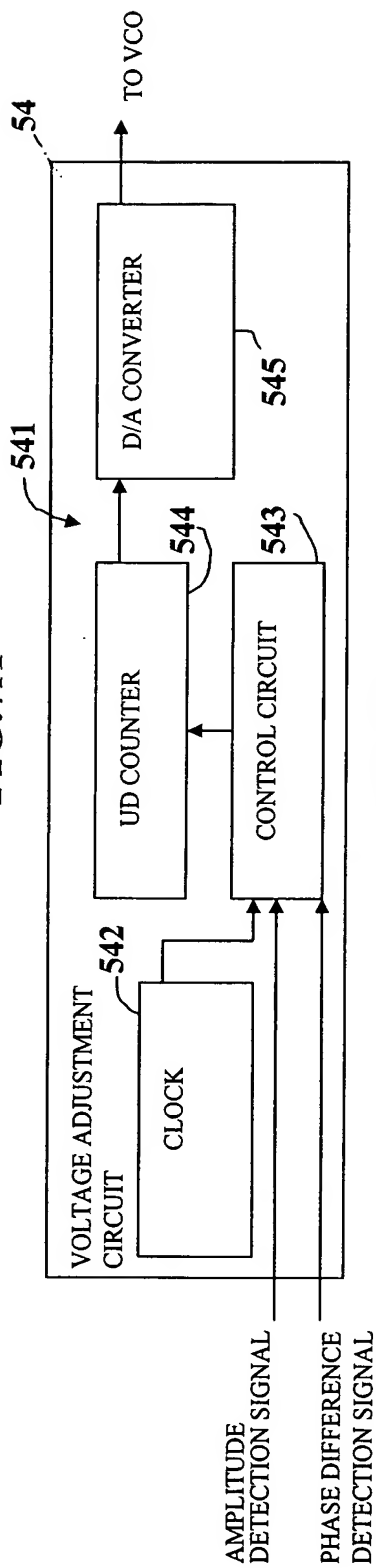

FIG. 7B

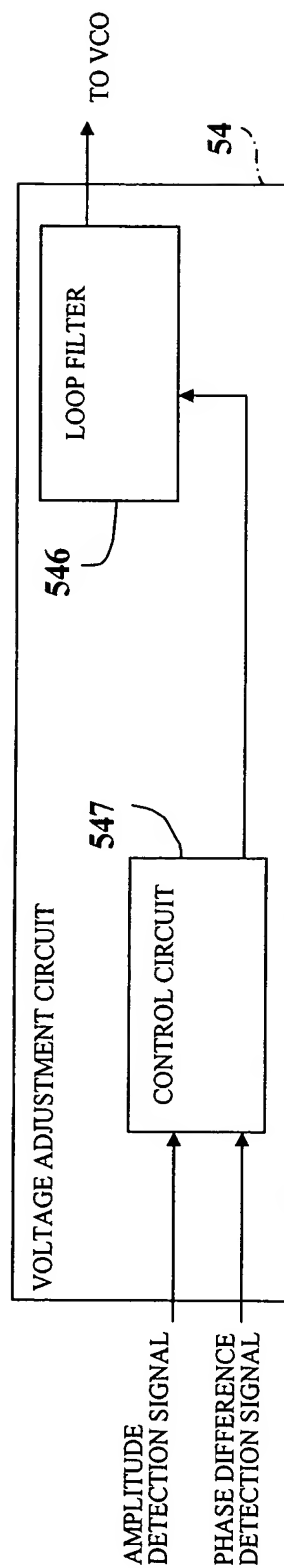

FIG. 7C

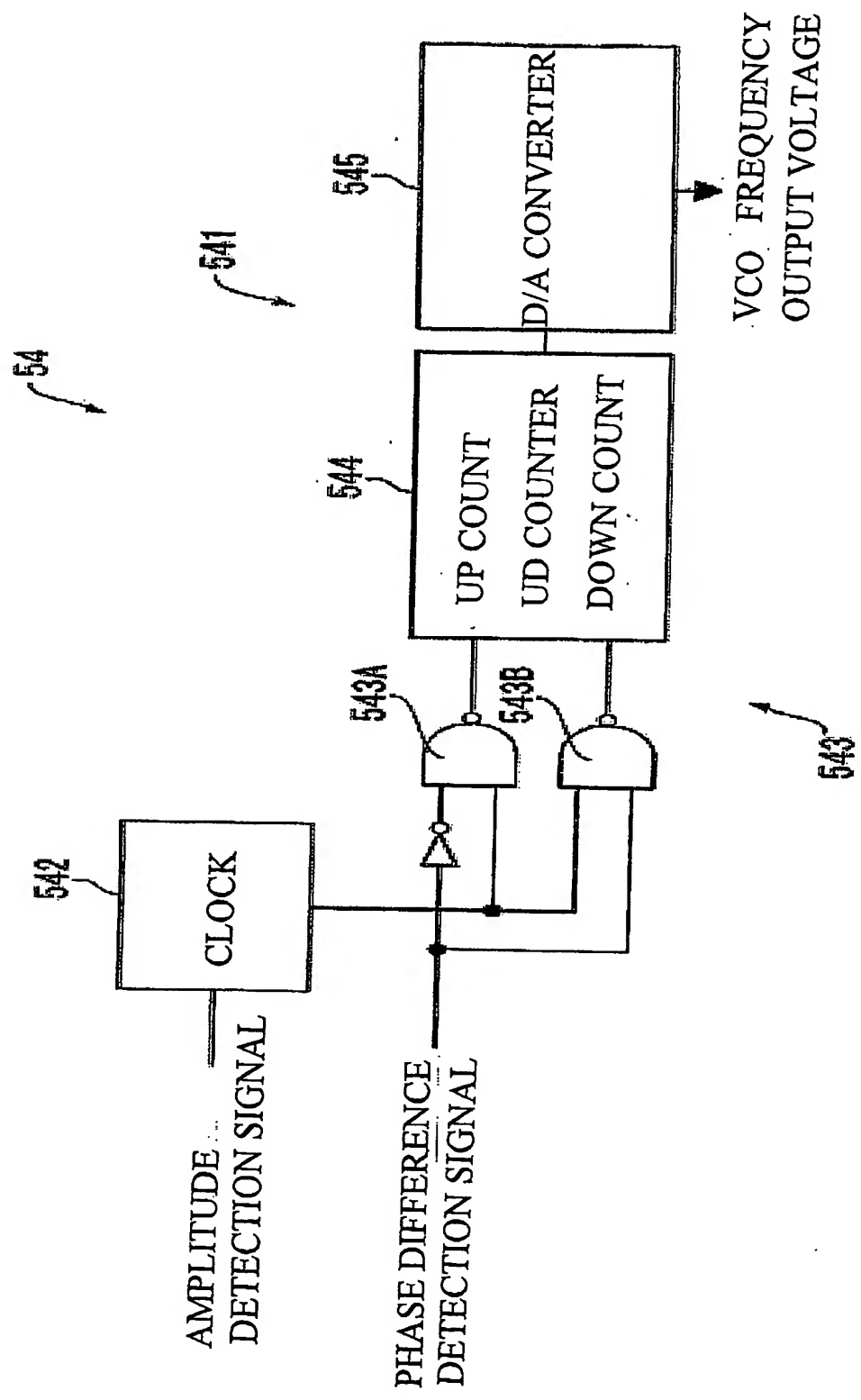

FIG.8

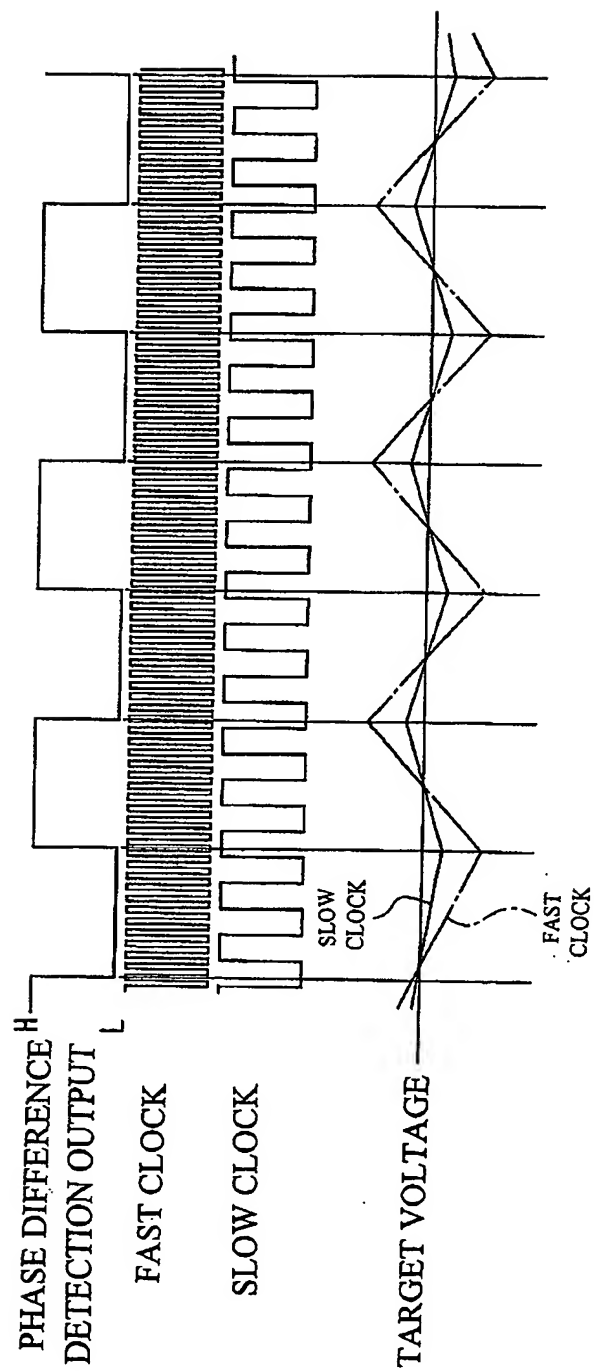

FIG.9





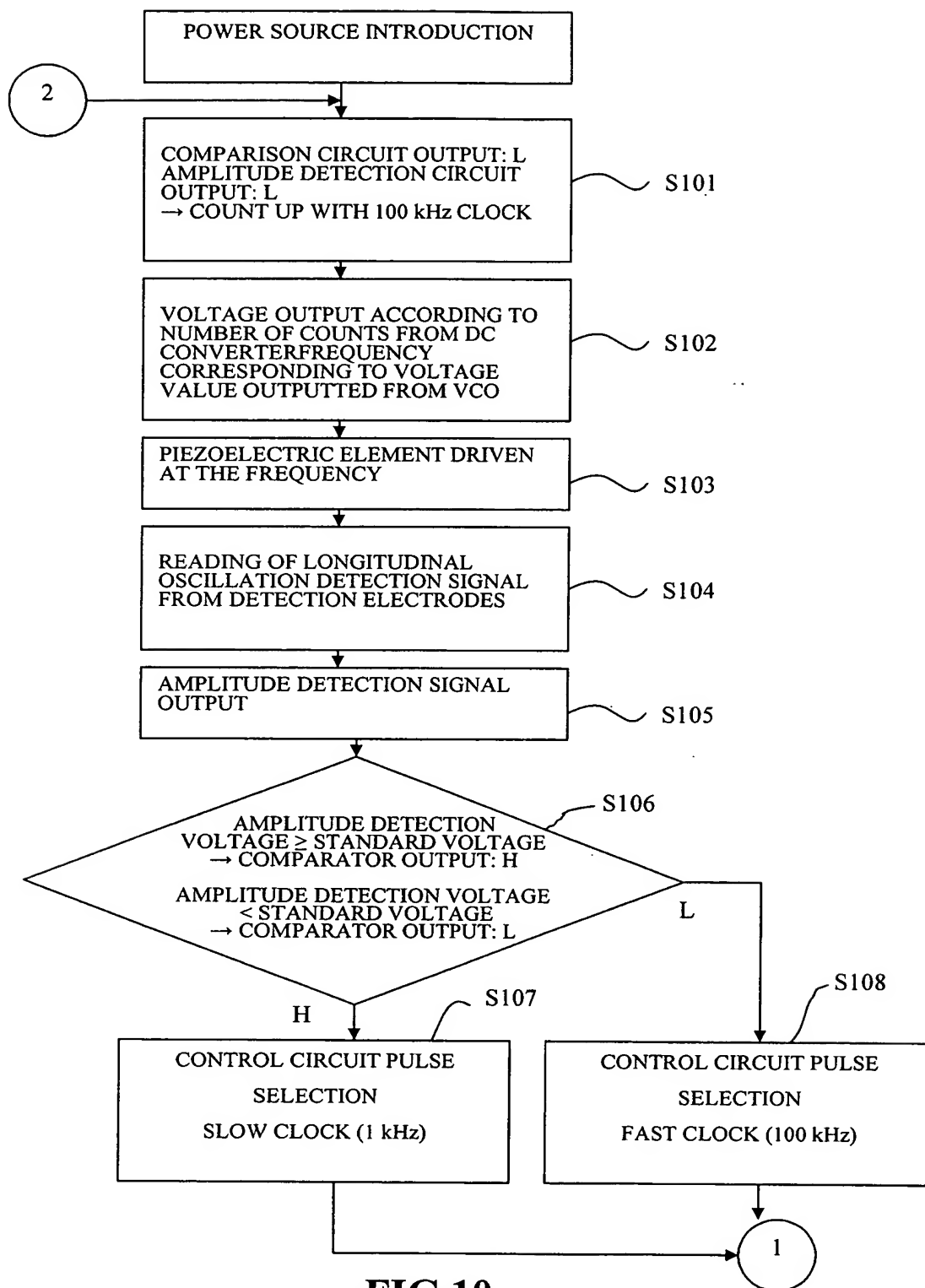

**FIG.10**



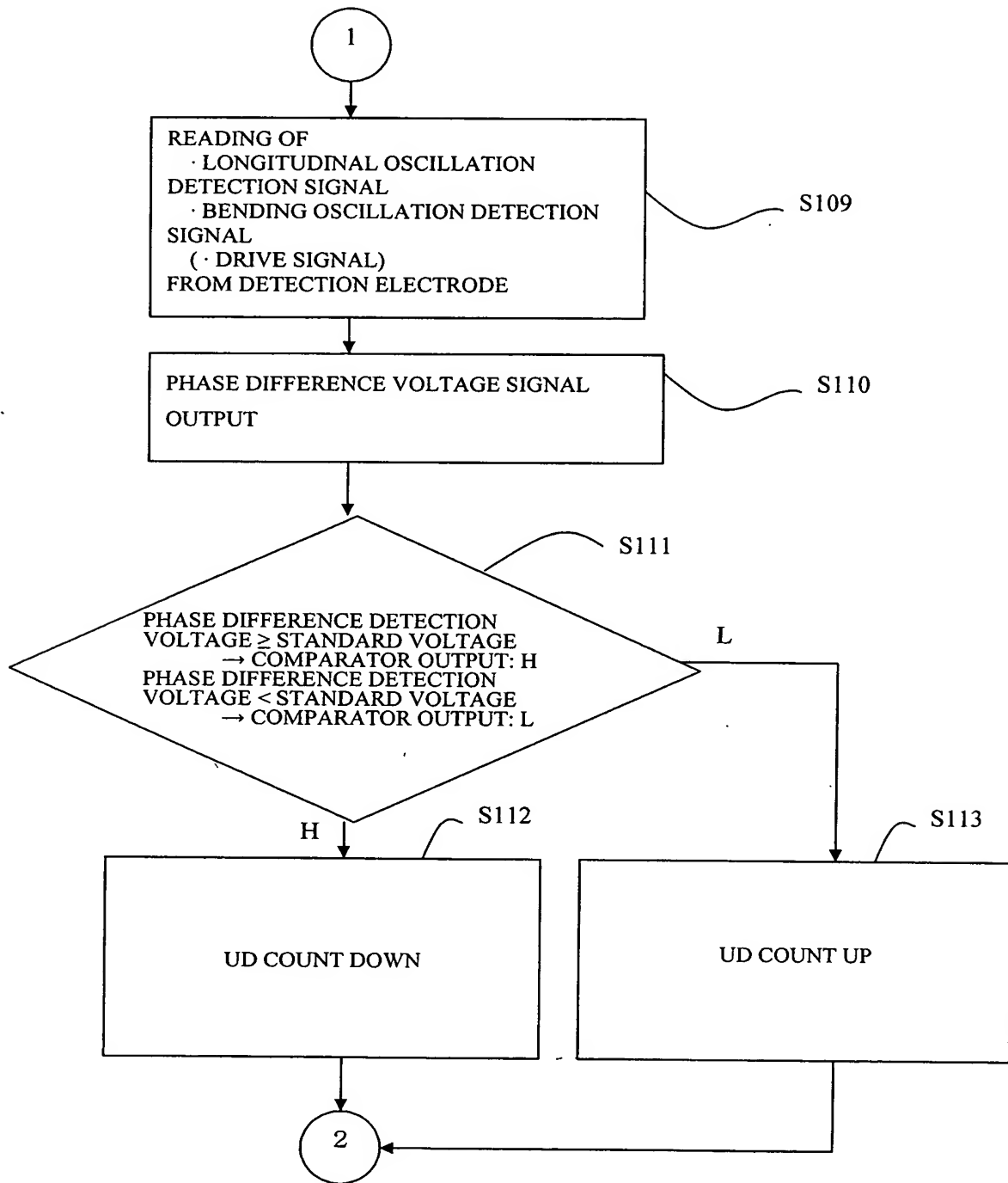

**FIG.11**

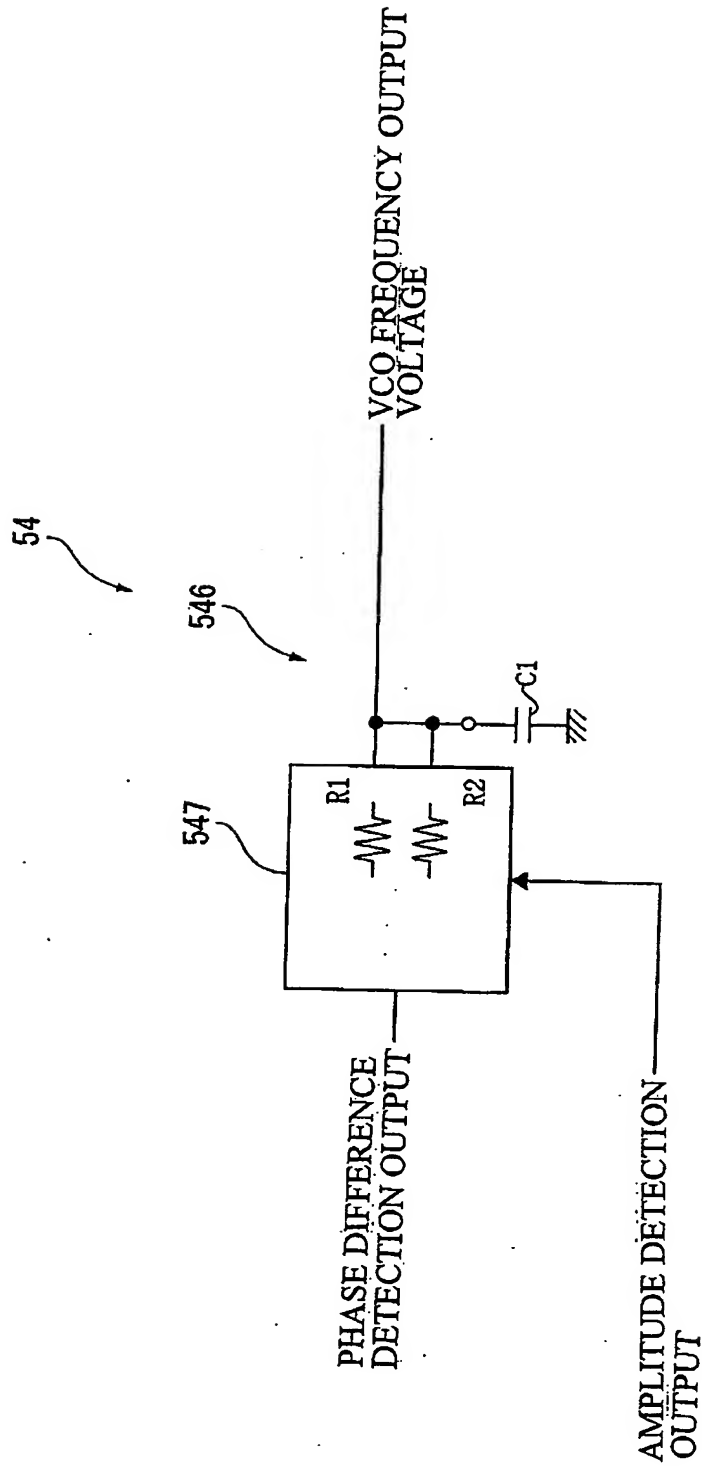

FIG.12



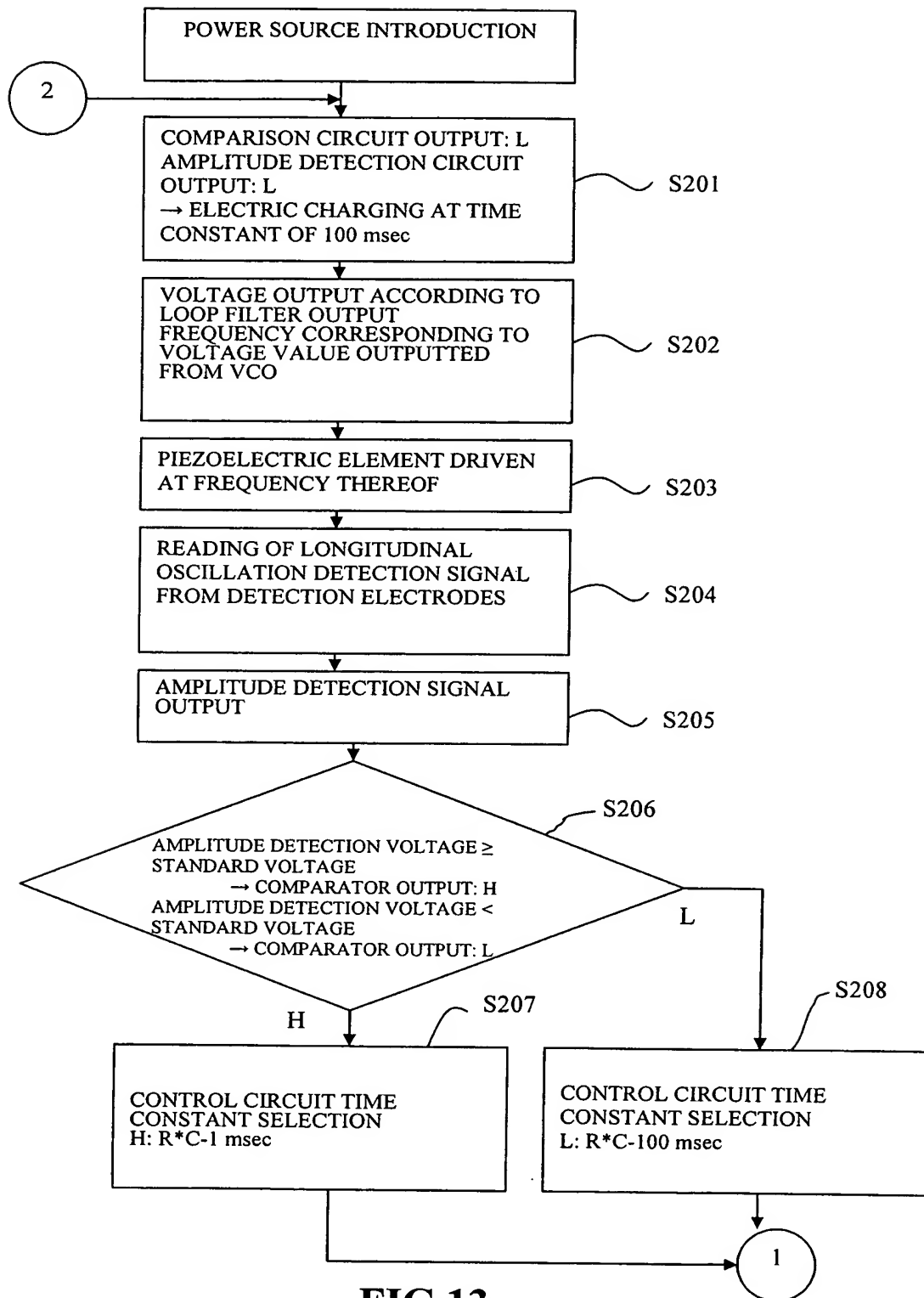

**FIG.13**



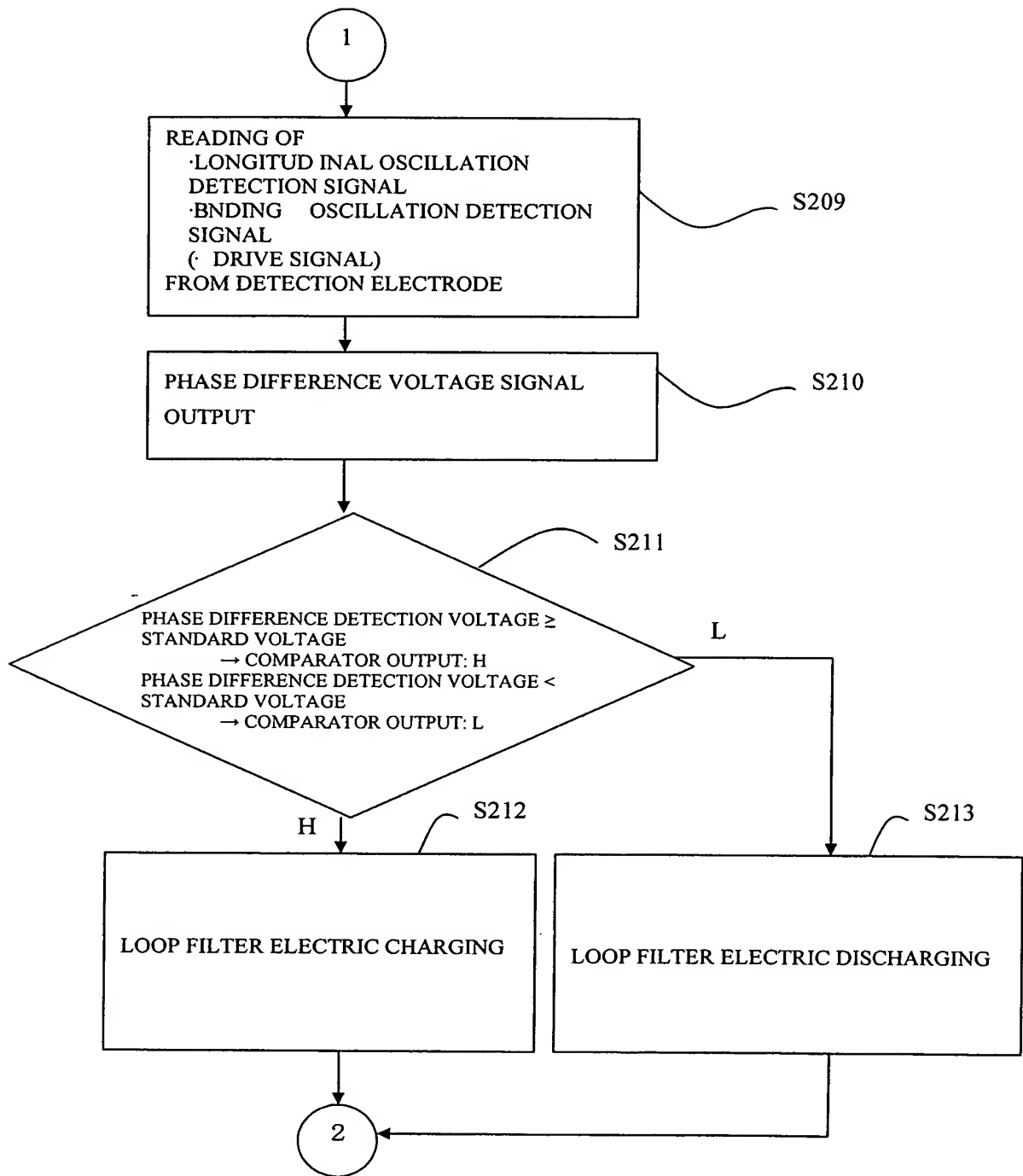

**FIG.14**

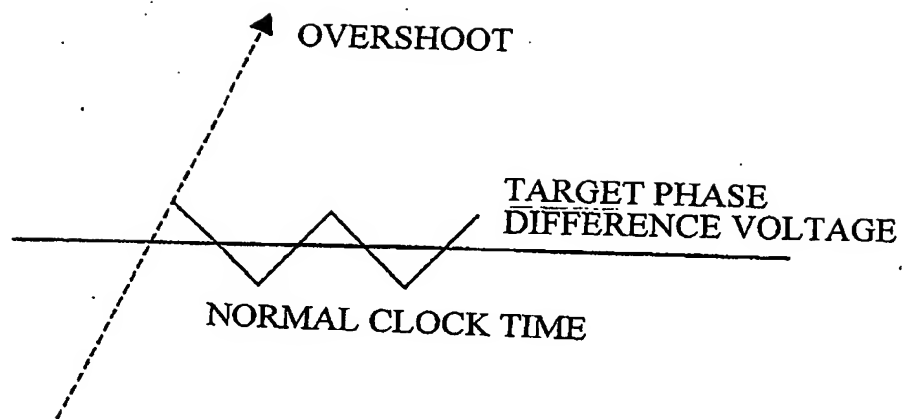

FIG.15

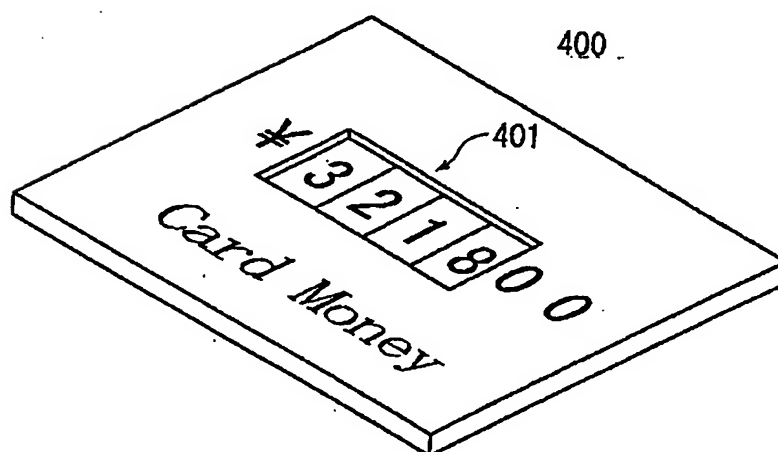

FIG.16

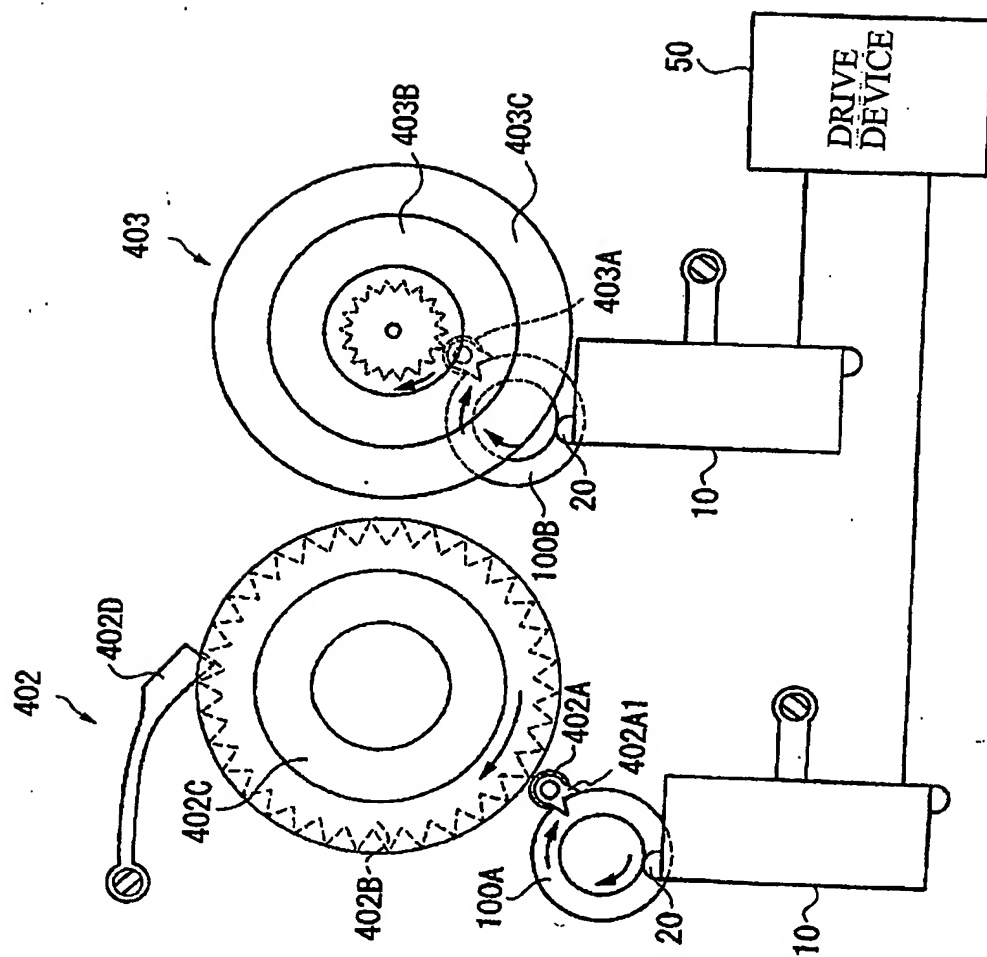

FIG.17

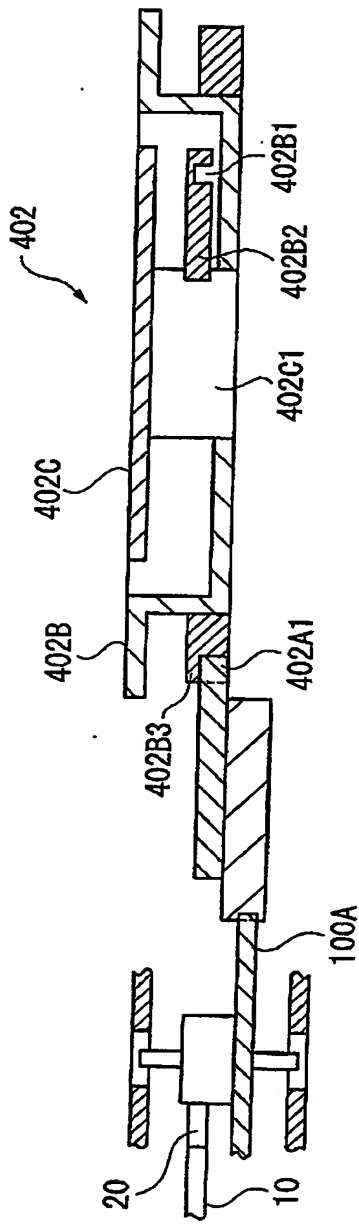

FIG.18



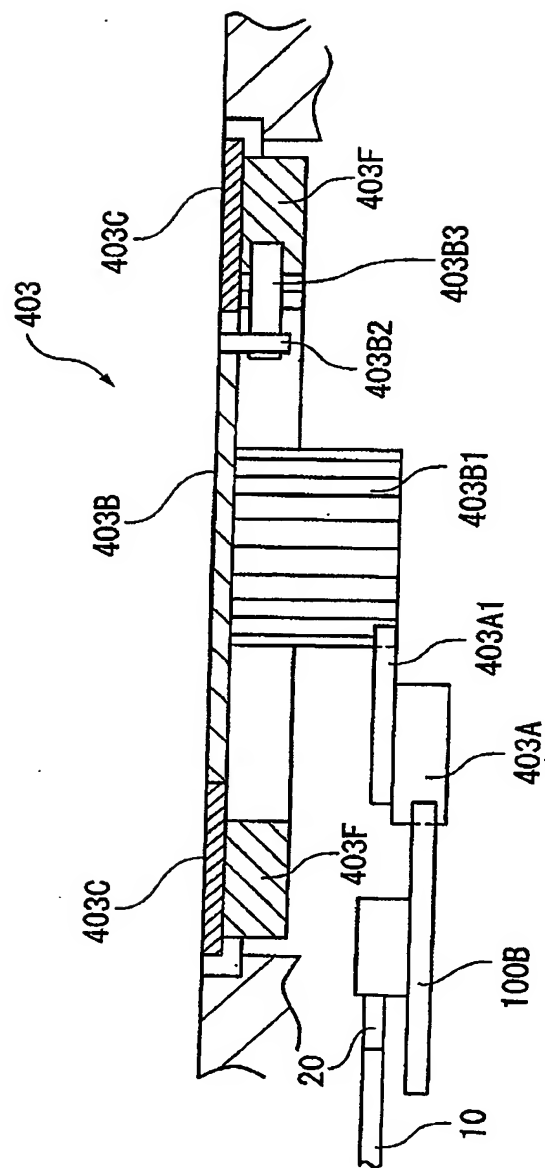

FIG. 19

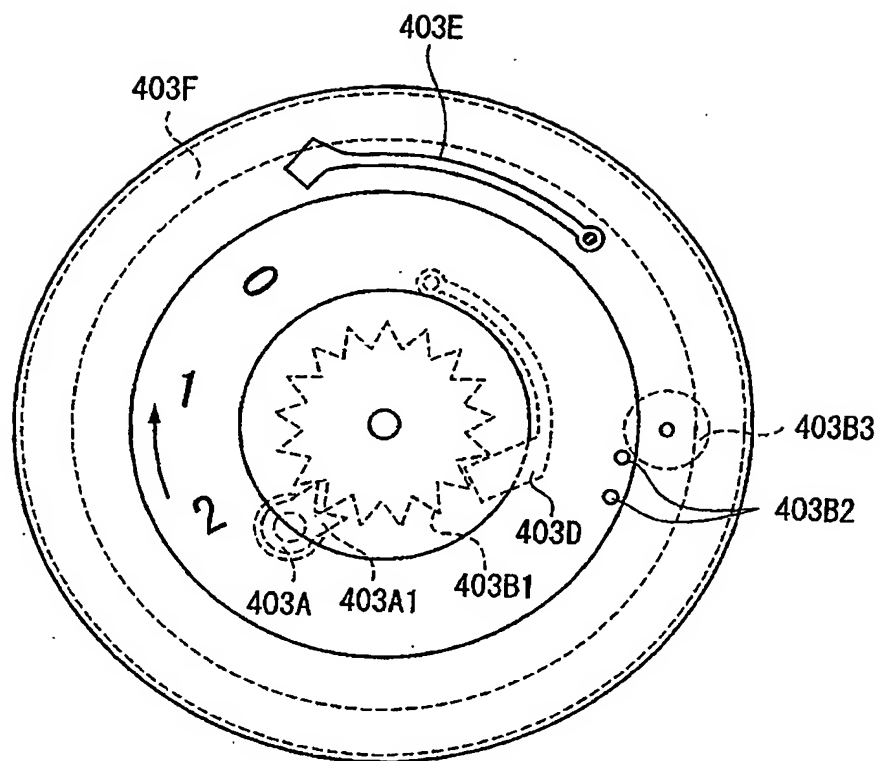

FIG.20

FIG.21